## Aseptic meningitis as a manifestation of a mitochondrial disorder

Josef Finsterer<sup>1</sup>, Klaus W. Preidler<sup>2</sup>

<sup>1</sup>Krankenanstalt Rudolfstiftung, Vienna, Austria <sup>2</sup>Diagnostic Center, Meidling, Vienna, Austria

Submitted: 11 June 2016 Accepted: 23 August 2016

Arch Med Sci 2018; 14, 5: 1180–1183 DOI: https://doi.org/10.5114/aoms.2016.64850 Copyright © 2016 Termedia & Banach

Myopathy is usually a disorder with muscle weakness, muscle wasting, abnormal electromyography, or abnormal muscle biopsy (electromyography – EMG) [1]. Occasionally, however, myopathy may either occur without symptoms or with only mild clinical manifestations, or even without symptoms and only elevated creatine kinase (CK) [2]. Electromyography is frequently normal or even shows neurogenic features. Muscle biopsy can be normal. If systems other than the muscle are additionally affected, myopathy is only a collateral feature in a multisystem disease or the patient suffers from a double or triple etc. trouble. Here we report a patient with a multisystem disease including myopathy, which is most likely attributable to a common cause.

The patient is a 45-year-old, Caucasian woman, height 166 cm, weight 60 kg, with a history of recurrent aseptic meningitis (no causative organism was detected) at age 24 years, at age 43 years, and at age 45 years. These episodes always started with sudden, prickly, holocranial headache, followed by > 40° fever and vomiting. After the first meningitis she developed residual headache lasting 1 year. Despite pleocytosis up to 393/3 cells, a causative agent was never detected. Each time the condition resolved completely without permanent sequelae under antibiotic treatment. Interestingly, the second aseptic meningitis was associated with aseptic pancreatitis. At age 43 years multiple cavernomas located in the frontal regions bilaterally, the pons, parahippocampally, and the occipital regions bilaterally were detected (Figure 1). From age 42 years she additionally recognised extreme fatigability and rapid exhaustion when carrying out simple daily activities. At age 43 years she experienced pontine bleeding being attributed to a cavernoma, for which she underwent gamma-knife therapy 1 month later. Shortly after gamma-knife, hyper-CK-aemia with a maximal value of 1582 U/l (n, < 170U/l) was diagnosed. From the same time, she also experienced generalised weakness and wasting of the entire musculature with a weight loss of altogether 17 kg. Though she was able to attend a fitness centre 3 times/week, she experienced muscle aches each time after exercising. For years she also had polydipsia with a fluid intake of up to 3 l/day. Her history was further noteworthy for nephrolithiasis, renal insufficiency, hyperlipidaemia, cholecystolithiasis, surgery for varicosities, haemorrhoids, recurrent syncopes as an adolescent, pneumonia as a child, left-sided habitual patella luxation requiring surgery, a rape at age 22 years, of which she did not notify the police, and depression since her best girlfriend passed away and more intense since gamma-knife therapy. Her first child was born in a breech presentation.

## Corresponding author:

Josef Finsterer MD, PhD Postfach 20 1180 Vienna, Austria Phone: +43 1 71165 92085 Fax: +43 1 4781711 E-mail: fifigs1@yahoo.de

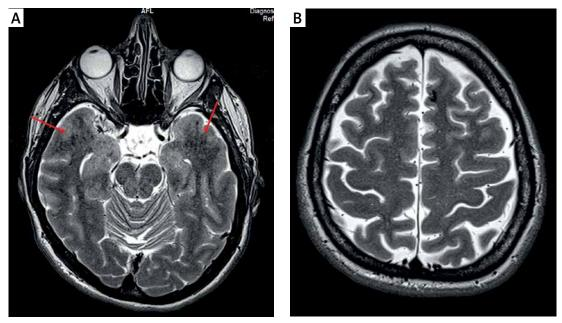

Figure 1. MRI T2-weighted images showing hypointensities in the temporal poles bilaterally, the midbrain, and the frontal lobe on the left side being interpreted as cavernomas

Her family history was positive for polydipsia (sister), multiple cavernomas of the skin (father, grandmother from the mother's side), hypothyroidism (mother, sister), hyper-CK-aemia (mother), diabetes (father, mother, grandfather from the mother's side), easy fatigability (mother, sister), blindness (grandmother from the father's side), depression (mother, grandmother from the mother's side), schizophrenia (sister of father, cousin from the father's side), psychiatric abnormality (female cousin), left-sided habitual patella luxation (daughter, sister), prostate cancer (father's brother), and astrocytoma (cousin from the father's side).

Clinical neurologic examination at age 45 years was normal except for sore neck muscles and myopia. Antibodies against viruses in the serum and CSF and *Toxocara canis* were negative. Nerve conduction studies, needle EMG, and echocardiography were normal. She did not consent to muscle biopsy or genetic work-up. She regularly took only bupropion (300 mg/day).

The presented patient is interesting for several aspects. First, the patient had exercise intolerance and hereditary hyper-CK-aemia without stigmas on clinical examination or EMG (Table I). Nonetheless, she experienced easy fatigability, muscle soreness after exercise, general weakness, wasting, weight loss, and there was constant hyper-CK-aemia at least since age 42 years. Since other organs were additionally involved (pancreas, kidneys, cerebrum, bones), the condition was regarded as a multisystem disease. The most frequent among the multisystem diseases with myopathy include myotonic dystrophies, respiratory chain defects,  $\beta$ -oxidation defects, choline kinase beta chain defects, Danon dis-

Parameter	RL	19.07.99*	17.01.11	28.06.14	09.07.14	22.12.14	5.03.15	23.04.15
СК	26–145 U/l	52	114	248	112	297	272	216
GOT	< 35 U/l	8	19	149	19	23	ND	ND
GPT	0–35 U/l	8	24	176	52	24	ND	30
GGT	0-40 U/l	7	16	360	349	15	ND	19
Amylase	28–100 U/l	32	ND	380	36	32	ND	ND
Lipase	13–60 U/l	ND	ND	1700	46	42	25	ND
Creatinine	0.5–0.9 mg/dl	1.0	0.68	0.88	0.97	0.98	0.89	1.04
GFR	> 90 ml/min/ 1.73 m² BS	ND	> 60	ND	ND	ND	69	57

RL – reference limits, \*reference limit at that time was < 70 U/l, CK – creatine kinase, GOT – glutamate oxalate transaminase, GPT – glutamatepyruvate transaminase, GGT –  $\gamma$ -glutamyl transpeptidase, GFR – glomerular filtration rate, ND – not done, BS – body surface.

 
 Table II. Differential diagnoses of aseptic meningitis

Differential	Reference
Viral meningitis	[8]
Mollaret's meningitis	[9]
Tuberculous meningitis	[30]
Kikuchi Fujimoto disease	[10]
Intracerebral hypotension	[33]
Drug-induced	[31]
Viral (with or without agent)	[8]
IgG4-related	[11]
Tsutsugamushi disease (scrub typhus)	[12]
Leptospirosis	[13]
Mitochondrial disorder	[14]
Giant leaking colloid cyst	[15]
Heat exposure	[16]
Systemic lupus erythematosus	[17]
Sjögren syndrome	[18]
Intrathecal morphine infusion	[19]
Extramedullary spinal teratoma	[20]
Kawasaki disease	[21]
Congenital apex cholesteatoma	[22]
Still's disease	[23]
lgG3 subclass deficiency	[24]
Macroprolactinoma	[25]
Sarcoidosis	[26]
Cerebral aneurysm	[27]
Wegener granulomatosis	[28]

ease, McLeod syndrome, and Barth syndrome. Myotonic dystrophy was excluded upon the clinical presentation and the normal EMG. Barth syndrome was excluded based on the fact that the patient was female. Danon disease was excluded due to absence of hypertrophic cardiomyopathy and intellectual decline. McLeod syndrome was excluded in the absence of anaemia, dementia, seizures, acanthocytes, and female gender. The most likely cause was an mitochondrial disorder (MID). Arguments for an MID in addition to myopathy are the cerebral manifestations, short stature, aseptic pancreatitis, renal insufficiency, nephrolithiasis, hereditary hyper-CK-aemia, polydipsia, hyperlipidaemia, unilateral habitual patella luxation, and the family history. The multisystem condition of the presented patient and of some of her relatives is noteworthy and suggests a mitochondrial multiorgan disorder syndrome (MIMODS) [3-7].

Second, the patient had recurrent aseptic meningitis of unknown aetiology, despite intensive work-up for various differentials (Table II) [8–28]. A viral cause was excluded upon repeated negative search for antibodies against viruses and for virus DNA. Mollaret's meningitis was excluded because of a negative HSV2 test [29]. Tuberculous meningitis [30] was excluded since the patient was not severely ill, since the course was of long duration without marked deterioration, and since the QuantiFERON blood test and PCR for Mycobacterium tuberculosis were negative. Drug-induced meningitis [31] was excluded since she was not regularly taking ibuprofen, zaltoprofen, carbamazepine, trimethoprim, ergot alkaloids, immunoglobulins, tumor necrosis factor (TNF)- $\alpha$ , ipilimumab, amoxicillin, or cetuximab [32]. Acute intracerebral hypotension [33] mimicking aseptic meningitis was excluded since the patient developed fever each time and since stigmas of low cerebrospinal fluid (CSF) pressure syndrome were absent on MRI. There was also no indication for a paraneoplastic origin of recurrent pleocytosis. Additionally, it is unclear whether aseptic meningitis truly resolved upon antibiotic treatment or spontaneously. Arguments for aseptic meningitis as a manifestation of an MID are that pancreatitis has been reported once in association with aseptic meningitis [34], that the currently presented patient had pancreatitis during the second aseptic meningitis, and that in a single patient aseptic meningitis was associated with vasoconstriction syndrome. also a rare manifestation of an MID [35].

Third, it remains speculative whether the multiple cavernomas are a manifestation of the suspected MID or a second trouble due to another cause. Both possibilities are conceivable. Arguments for a common cause of the condition are that features of an MID and at least cutaneous cavernomas were also present in other family members, that vascular involvement is well established as a manifestation of MIDs [36], and that cyst formation in the liver, pancreas or kidney may also indicate an MID. Arguments against a common cause of the cavernomas and the MID are that cavernomas have not been reported in patients with a MID so far, that cavernomas of the skin and the cerebrum may have a different aetiology, and that aseptic meningitis has been reported in association with cavernomas only once [37]. In this patient with at least 9 episodes of aseptic meningitis a single cavernoma was accidentally found on cerebral MRI [37].

In conclusion, this case shows that myopathy with multisystem involvement suggests an MID, that the MID may manifest as aseptic meningitis and multiple cavernomas, and that myopathy in the MID may manifest with muscle symptoms and hyper-CK-aemia but normal clinical examination and EMG.

## Conflict of interest

The authors declare no conflict of interest.

## References

- 1. Finsterer J. Diagnosis of myopathies. Fortschr Neurol Psychiatr 2010; 78: 382-93.
- 2. Feng Q. Approach to clinical and genetic characterization of statin-induced myopathy. Methods Mol Biol 2014; 1175: 67-90.
- 3. Finsterer J, Bastovansky A. Multiorgan disorder syndrome (MODS) in an octagenarian suggests mitochondrial disorder. Rev Med Chil 2015; 143: 1210-4.
- 4. Finsterer J, Frank M. Diagnosing mitochondrial disorder without sophisticated means. Acta Med Iran 2015; 53: 659-62.
- Finsterer J, Zarrouk-Mahjoub S. Mitochondrial disorders may mimic amyotrophic lateral sclerosis at onset. Sultan Qaboos Univ Med J 2016; 16: e92-5.
- 6. Finsterer J, Stöllberger C. Oncocytoma and noncompaction in metabolic myopathy. Int J Cardiol 2016; 207: 382-3.
- Finsterer J, Mishra A. Frequency and pattern of multiorgan disorder syndrome (MODS) in definite mitochondrial disorders. Eur J Neurol 2015; 15 (Suppl 1): 839.
- Jarrin I, Sellier P, Lopes A, et al. Etiologies and management of aseptic meningitis in patients admitted to an internal medicine department. Medicine (Baltimore) 2016; 95: e2372.
- 9. Pearce JM. Mollaret's meningitis. Eur Neurol 2008; 60: 316-7.
- 10. Choi YJ, Lee SH, Lee JK, et al. Aseptic meningitis in Kikuchi's disease mimicking tuberculous meningitis. Neurol Sci 2013; 34: 1481-3.
- Lindstrom KM, Cousar JB, Lopes MB. IgG4-related meningeal disease: clinico-pathological features and proposal for diagnostic criteria. Acta Neuropathol 2010; 120: 765-76.
- 12. Sood AK, Chauhan L, Gupta H. CNS Manifestations in Orientia tsutsugamushi Disease (Scrub Typhus) in North India. Indian J Pediatr 2016; 83: 634-9.
- Mahesh M Mbbs Md, Shivanagappa M Mbbs Md, Venkatesh CR Mbbs Md. Bilateral abducent palsy in leptospirosis – an eye opener to a rare neuro ocular manifestation: a case report. Iran J Med Sci 2015; 40: 544-7.
- 14. Hsu YC, Yang FC, Perng CL, Tso AC, Wong LJ, Hsu CH. Adult-onset of mitochondrial myopathy, encephalopathy, lactic acidosis, and stroke-like episodes (MELAS) syndrome presenting as acute meningoencephalitis: a case report. J Emerg Med 2012; 43: e163-6.
- 15. Bakhtevari MH, Sharifi G, Jabbari R, et al. Giant leaking colloid cyst presenting with aseptic meningitis: review of the literature and report of a case. World Neurosurg 2015; 84: 1997-2001.
- 16. Stuve O, Marder E, Okai A, Stettner M, Kieseier BC. Heat exposure and bicycling trigger recurrent aseptic meningitis: a case report. BMC Neurol 2014; 14: 230.
- Gupta A, Jogi V, Goyal MK, Modi M, Khurana D. Chronic meningitis in systemic lupus erythematosus: an unusual etiology. Ann Indian Acad Neurol 2014; 17: 426-8.
- Ishida K, Uchihara T, Mizusawa H. Recurrent aseptic meningitis: a new CSF complication of Sjogren's syndrome. J Neurol 2007; 254: 806-7.
- 19. Codipietro L, Maino P. Aseptic arachnoiditis in a patient treated with intrathecal morphine infusion: symptom

resolution on switch to ziconotide. Neuromodulation 2015; 18: 217-20.

- Mpayo LL, Liu XH, Xu M, Wang K, Wang J, Yang L Extramedullary spinal teratoma presenting with recurrent aseptic meningitis. Pediatr Neurol 2014; 50: 655-7.
- 21. Du Z. A case of neonatal incomplete Kawasaki disease complicated with aseptic meningitis. Zhonghua Er Ke Za Zhi 2014; 52: 63-4.
- 22. MacKeith SA, Soledad-Juarez M, Tiberti L, Orfila D. Recurrent aseptic meningitis as a rare but important presentation of congenital petrous apex cholesteatoma: the value of appropriate imaging. BMJ Case Rep 2014; 2014: pii: bcr2013010390. doi: 10.1136/bcr-2013-010390.
- 23. Tsuchiya H, Tsuno H, Kaneko S, et al. Complete atrioventricular block and aseptic meningitis in a patient with adult-onset Still's disease and concurrent hemophagocytic syndrome. Mod Rheumatol 2015; 25: 332-3.
- Vehapoglu A, Ozgurhan G, Demir AD, Uzuner S, Nursoy MA, Turkmen S. Recurrent meningitis in a child with IgG3 subclass deficiency. J Pak Med Assoc 2014; 64: 963-5.
- Boscolo M, Baleriaux D, Bakoto N, Corvilain B, Devuyst F. Acute aseptic meningitis as the initial presentation of a macroprolactinoma. BMC Res Notes 2014; 7: 9. doi: 10.1186/1756-0500-7-9.
- 26. Krumholz A, Stern BJ. Neurologic manifestations of sarcoidosis. Handb Clin Neurol 2014; 119: 305-33.
- 27. Saleem MA, Macdonald RL. Cerebral aneurysm presenting with aseptic meningitis: a case report. J Med Case Rep 2013; 7: 244.
- 28. Benucci M, Li Gobbi F, Panconesi P, Manfredi M, Sarzi-Puttini P, Atzeni F. Granulomatosis polyangiitis associated with meningeal involvement: response to rituximab therapy after failure of cyclophosphamide. Reumatismo 2013; 65: 90-4.
- 29. Kruis T, Kredel L, Nassir M, Godbersen M, Schneider T. Benign recurring aseptic meningitis: what requires our attention? Internist (Berl) 2016; 57: 188-93.
- 30. Kurien R, Sudarsanam TD, Samantha S, Thomas K. Tuberculous meningitis: a comparison of scoring systems for diagnosis. Oman Med J 2013; 28: 163-6.
- Rowley D, Houlihan L, McFaul K, Clarke S, Lyons F. A diagnostic dilemma: drug-induced aseptic meningitis in a 45-year-old HIV-positive man. Int J STD AIDS 2014; 25: 309-11.
- 32. Prieto-González S, Escoda R, Coloma E, Grau JM. Amoxicillin-induced acute aseptic meningitis. J Clin Neurosci 2011; 18: 443-4.
- 33. Balkan II, Albayram S, Ozaras R, et al. Spontaneous intracranial hypotension syndrome may mimic aseptic meningitis. Scand J Infect Dis 2012; 44: 481-8.
- 34. Makhoul E, Yazbeck C, Zaarour A, Chelala A, Ajami B, Jreige W. Acute pancreatitis and aseptic meningitis: Rare complications of Salmonella paratyphi infection. Arab J Gastroenterol 2015; 16: 29-30.
- Leung LY, Brett M, Zurawski J, Kumar S. Recurrent aseptic meningitis with reversible cerebral vasoconstriction. J Neurol Sci 2014; 339: 239-40.
- Finsterer J, Zarouk-Mahjoub S. Mitochondrial vasculopathy. World J Cardiol 2016; 8: 333-9.
- Frieden TR, Piepmeier J, Murdoch GH, Bia FJ. Recurrent aseptic meningitis for 24 years: diagnosis and treatment of an associated lesion. Yale J Biol Med 1990; 63: 593-9.